Journal for ImmunoTherapy of Cancer

POSTER PRESENTATION

Utilizing quantitative immunohistochemistry for relationship analysis of tumor microenvironment of head and neck cancer patients

Zipei Feng^{1*}, Tarsem Moudgil¹, Allen Cheng¹, Christopher Paustian¹, Rieneke van de Ven¹, Christopher Dubay¹, Hong-Ming Hu¹, Tuan Bui², Tyler Hulett¹, Traci Hilton³, Carlo Bifulco¹, Richard B Bell², Bernard A Fox^{1,4}

From Society for Immunotherapy of Cancer 29th Annual Meeting National Harbor, MD, USA. 6-9 November 2014

Background

Analysis of tumor-infiltrating immune cells using quantitative immunohistochemistry (IHC) has proved to be a powerful prognostic biomarker in colon cancer [1,2]. Similar observations have been made in patients with oral, head and neck squamous cell carcinoma (OHNSCC), where CD8 infiltration is associated with prolonged survival [3]. Recently, advancements are made in multiplex imaging and relationship analysis to better delineate suppressive mechanisms within the tumor microenvironment, which may direct immune interventions that augment tumor-specific immune response.

Purpose

The purpose of this investigation was to apply multiplex immunohistochemistry and objective assessment techniques to identify biomarkers that correlate with HPV status, T cell infiltrate, and patient survival. Relationships analysis between immune markers and tumor cells will also be performed to examine the dynamic interactions that occur within the tumor microenvironment.

Methods

92 subjects with biopsy-proven OHNSCC from different sub-sites underwent surgery with curative intent and were enrolled into this *prospective*, IRB approved protocol. Formalin-fixed-paraffin-embedded (FFPE) samples of patients' primary tumor or metastatic lymph nodes are obtained and stained for markers including CD4, CD8, CD137, CD163, interferon-gamma, arginase I, PD-L1, and class I, using the PerkinElmer Opal system. Images are scanned

¹Earle A. Chiles Research Institute, Providence Cancer Center; Department of Cancer Biology, Oregon Health & Science University, Portland, OR, USA Full list of author information is available at the end of the article

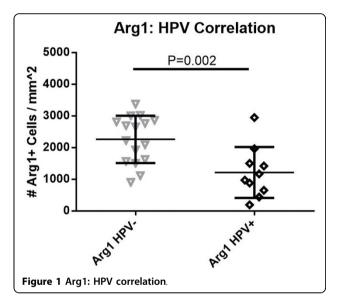

and analyzed using PerkinElmer Vectra system. Single stains are being done simultaneously using Ventana Benchmark XT and analyzed using Definiens platform.

Results

Preliminary results analyzed from 24 patients showed positive correlation between CD8 immune infiltrate within the tumor and HPV status (P = 0.05). Level of Arg1 within the tumor microenvironment showed a stronger correlation with HPV status (Figure 1), and inversely correlated with CD8 infiltrate (P = 0.03). Interestingly, the number of IFN- γ positive CD8 cells has no correlation with PD-L1 status in the subset of the patients that we have analyzed



© 2014 Feng et al.; licensee BioMed Central Ltd. This is an Open Access article distributed under the terms of the Creative Commons Attribution License (http://creativecommons.org/licenses/by/4.0), which permits unrestricted use, distribution, and reproduction in any medium, provided the original work is properly cited. The Creative Commons Public Domain Dedication waiver (http:// creativecommons.org/publicdomain/zero/1.0/) applies to the data made available in this article, unless otherwise stated.

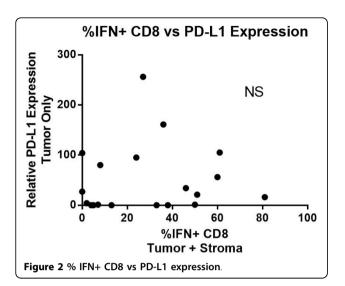

(Figure 2) - implying potential constitutive expression of PD-L1 in a subset of these patients.

Conclusion

While still early, the technique is reproducible and can provide useful information on the relationships between various cells within the tumor microenvironment. Planned studies will assess the interplay between these markers in larger cohorts of patients with long-term follow-up, which aims to provide insights that may be exploited to develop novel therapeutic strategies that will improve outcomes of patients with OHNSCC.

Support

Steve and Cindy Harder, Nancy and Wes Lematta, Robert W. and Elsie Franz, Lynn and Jack Loacker and The Chiles foundation.

Authors' details

¹Earle A. Chiles Research Institute, Providence Cancer Center; Department of Cancer Biology, Oregon Health & Science University, Portland, OR, USA. ²Oral, Head and Neck Cancer Program and Clinic, Providence Cancer Center, OR, USA. ³UbiVac, USA. ⁴Molecular Microbiology and Immunology, OHSU, Portland, OR, Portland, OR, USA.

Published: 6 November 2014

References

- Pages F, Berger A, Camus M, Sanchez-Cabo F, Costes A, et al: Effector memory Tcells, early metastasis, and survival in colorectal cancer. N Engl J Med 2005, 353(25):2654-66, Dec 22.
- Galon J, Costes A, Sanchez-Cabo F, Kirilovsky A, et al: Type, density, and location of immune cells within human colorectal tumors predict clinical outcome. Science 2006, 313, Sept 29.
- Pretscher D, Distel LV, Grabenbauer GG, Wittlinger M, Buettner M, Niedobitek G: Distribution of immune cells in head and neck cancer: CD8T-cells and CD20+ B-cells in metastatic lymph nodes are associated with favourable outcome in patients with oro- and hypopharyngeal carcinoma. *BMC Cancer* 2009.

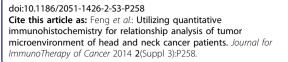

Submit your next manuscript to BioMed Central and take full advantage of:

- Convenient online submission
- Thorough peer review
- No space constraints or color figure charges
- Immediate publication on acceptance
- Inclusion in PubMed, CAS, Scopus and Google Scholar
- Research which is freely available for redistribution

) BioMed Central

Submit your manuscript at www.biomedcentral.com/submit