CASE REPORT

Open Access

Radiation myelitis after pembrolizumab administration, with favorable clinical evolution and safe rechallenge: a case report and review of the literature



Marcela Carausu¹, Arnaud Beddok², Adriana Langer³, Nicolas Girard^{4,5}, François-Clément Bidard^{1,6}, Marie-Ange Massiani¹, Damien Ricard^{7,8} and Luc Cabel^{1,6*}

Abstract

Background: Neurologic complications as myelitis are very rare but extremely deleterious adverse effects of both immunotherapy and radiotherapy. Many recent studies have focused on the possible synergy of these two treatment modalities due to their potential to enhance each other's immunomodulatory actions, with promising results and a safe tolerance profile.

Case presentation: We report here the case of a 68-year-old man with metastatic non-small-cell lung cancer (NSCLC) who developed myelitis after T12-L2 vertebral radiotherapy, with motor deficit and sphincter dysfunction, while on treatment with pembrolizumab (an immune checkpoint inhibitor). The spinal abnormalities detected by magnetic resonance imaging (MRI), suggestive of myelitis, faithfully matched the area previously irradiated with 30 Gy in 10 fractions, six and a half months earlier. After immunotherapy discontinuation and steroid treatment, the patient rapidly and completely recovered. On progression, pembrolizumab was rechallenged and, after 8 cycles, the patient is on response and there are no signs of myelitis relapse.

Conclusion: The confinement within the radiation field and the latency of appearance are suggestive of delayed radiation myelopathy. Nevertheless, the relatively low dose of radiation received and the full recovery after pembrolizumab discontinuation and steroid therapy plead for the contribution of both radiotherapy and immunotherapy in the causality of this complication, as an enhanced inflammatory reaction on a focal post-radiation chronic inflammatory state. In the three previously described cases of myelopathy occurring after radiotherapy and immunotherapy, a complete recovery had not been obtained and the immunotherapy was not rechallenged. The occurrence of a radiation recall phenomenon, in this case, can not be excluded, and radiation recall myelitis has already been described with chemotherapy and targeted therapy. Safe rechallenges with the incriminated drug, even immunotherapy, have been reported after radiation recall, but we describe it for the first time after myelitis.

Keywords: Radiation myelitis, Pembrolizumab, Lung cancer, Immune checkpoint inhibitor

* Correspondence: luc.cabel@curie.fr

¹Department of Medical Oncology, Institut Curie, Saint Cloud, France ⁶Université de Versailles Saint-Quentin-en-Yvelines, Université Paris-Saclay, Paris. France

Full list of author information is available at the end of the article



© The Author(s). 2019 **Open Access** This article is distributed under the terms of the Creative Commons Attribution 4.0 International License (http://creativecommons.org/licenses/by/4.0/), which permits unrestricted use, distribution, and reproduction in any medium, provided you give appropriate credit to the original author(s) and the source, provide a link to the Creative Commons license, and indicate if changes were made. The Creative Commons Public Domain Dedication waiver (http://creativecommons.org/publicdomain/zero/1.0/) applies to the data made available in this article, unless otherwise stated.

Background

The spinal cord is a critical dose-limiting organ in the context of radiotherapy, with possibly devastating consequences of its radiation-induced toxicity.

Radiation myelopathy can occur in two different clinical patterns. Early delayed or transient myelopathy usually occurs after a delay of 6 weeks to 6 months, mostly consists of Lhermitte's phenomenon and is self-limiting. Delayed or progressive myelopathy is a chronic progressive disease, usually developing after more than 6 months after the completion of radiotherapy (most often after 9 to 15 months) [1–3]. Its clinical manifestations range from minor motor and sensory deficits to a Brown–Séquard syndrome, transverse myelopathy, and bladder and bowel dysfunctions [1]. There is no proven long-term treatment, although several strategies might bring temporary and partial improvement, such as steroid therapy, hyperbaric oxygen, anticoagulation, or antiangiogenics [1].

Radiation myelopathy is a rare condition, especially with the improvement in the delivery techniques, but reports of it have recently reemerged in the context of spine stereotactic body radiation therapy, or combination therapy with anticancer drugs (chemotherapy, targeted drugs or immunotherapy) [4-6].

The synergistic effects of radiotherapy and immunotherapy as an anticancer association are increasingly being studied, with multiple trials showing promising results [7], but also the possible occurrence of pathologic immune responses and synergistic adverse effects, as well [7, 8].

Pembrolizumab is an immune checkpoint inhibitor (ICI), an anti-PD-1 antibody, approved for the treatment of metastatic non-small-cell lung cancer (NSCLC).

We report here the case of a patient who developed myelopathy while under pembrolizumab for metastatic NSCLC, at six and a half months after he underwent radiotherapy for metastatic spine lesions, with full recovery of the myelopathy and safe rechallenge of the ICI.

Case presentation

A 68-year-old man without significant past medical history was diagnosed with advanced lung adenocarcinoma (*KRAS* mutated) with synchronous hepatic, pulmonary, and bone metastases. Because of painful L1 spinal epiduritis (Fig. 1a, b), without any sensory or motor deficit, tridimensional conformational radiotherapy was delivered to the vertebra T12 - L2, at a dose of 30 Gy in 10 fractions and 12 days. Fifteen days later, immunotherapy was initiated using pembrolizumab (PD-L1 expression score > 50%, no *EGFR* mutations nor *ALK* translocations). After 8 cycles (24 weeks), computed tomography (CT) evaluation showed an almost complete tumor response (Fig. 2b), but the patient began to present muscle Page 2 of 6

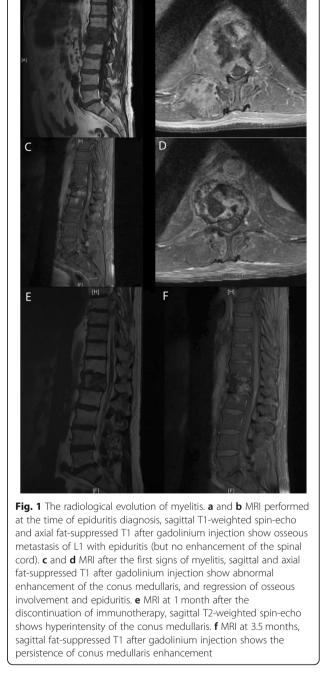

weakness in the left lower limb, paresthesia, difficulty urinating, and rapid bowel movements. Magnetic resonance imaging (MRI) of the spine showed spinal cord edema with T1 hypointense signal and patchy gadolinium enhancement at T12-L1 levels, suggestive of focal myelitis and that the osseous tumoral involvement and epiduritis had regressed (Fig. 1c, d). As the spinal abnormalities matched the irradiated site, a dosimetric study analysis was performed, which confirmed the maximal dose of 30 Gy received in this

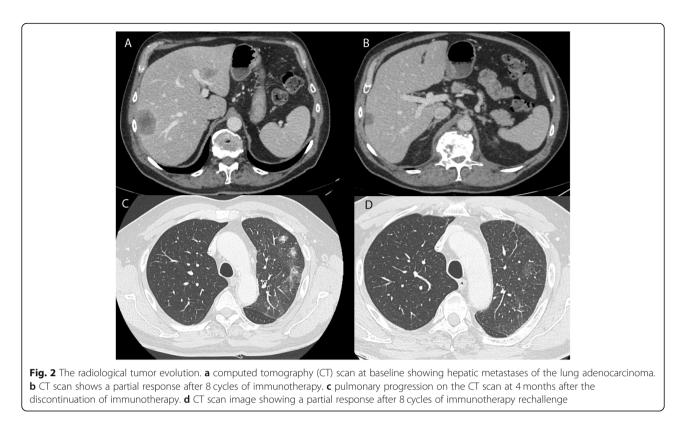

region (Fig. 3). The cerebrospinal fluid analysis revealed moderately elevated proteinorachy (0.84 g/l). The intrathecal immunoglobulin synthesis was negative, there were no antineural antibodies, and the cytology was negative for inflammatory or tumor cells. Pembrolizumab was discontinued, and the patient received oral steroid treatment (60 mg/day), tapered over the next 2 months. After 48 h of steroid therapy, there was significant improvement of the symptomatology, which completely disappeared after 3 weeks. After 14 weeks, the patient remained asymptomatic, with radiological improvement in myelitis (Fig. 1f). Unfortunately, pulmonary disease progression

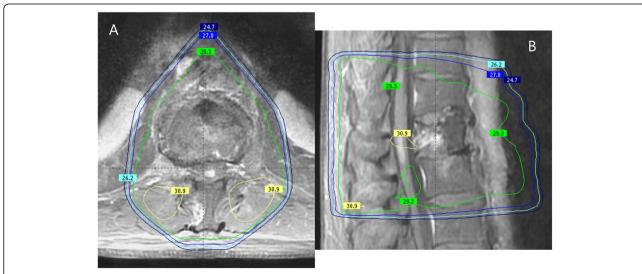

Fig. 3 Dosimetry study for the site of myelitis. **a** and **b** present an image fusion between the MRI showing the location of the myelitis (gadolinium-enhanced fat-saturated T1-weighted) and the treatment plan. The angle beams used: one anterior and two oblique posterior beams. The green isodose represents 98% of the prescribed dose (29.3 Gy) and the yellow isodose 103% of the prescribed dose (30.9 Gy). On both pictures, we can see that the dose received at the site of myelitis is 30 Gy

was noted (Fig. 2c). In this context, pembrolizumab was resumed and, after 8 cycles, no relapse of myelitis was observed clinically nor radiologically, with partial tumor response at the CT reevaluation (Fig. 2d).

Discussion and conclusions

In the described case, the spinal injury faithfully corresponds to the irradiated site, which strongly pleads for the influence of the previous radiotherapy in the etiology of myelitis. Moreover, the latency of appearance is in line with the one described for delayed radiation myelopathy (DRM), although at the inferior limit, and no tumoral or other possible cause was found.

However, the radiation dose received by the thoracic spine is well below the recognized tolerance dose and the doses previously reported with progressive myelopathy [4, 9]. According to previous studies, the spinal cord shows a high fractionation sensitivity, typical for late-responding normal tissues and characterized by a low ratio of the linear-quadratic parameters of the cell survival curve (α/β) [9–11]. When calculating the linear-quadratic equivalent dose at 2 Gy per fraction (LQED₂), or the biologically equivalent dose if given in 2 Gy-fractions (for the cases when the daily fractions were higher than 2 Gy), some authors have estimated that an appropriate α/β ratio was close to 2 Gy [10], while others have favored an even lower value of 0.9 [11] or 0.87 Gy [4, 9]. Using this latter value, the estimated probability of myelopathy of the cervical spinal cord was found to be 0.03% for a total dose of 45 Gy and 0.2% for 50 Gy [9], or < 1% and < 10% for 54 Gy and 61 Gy, using conventional fractionation of 1.8-2 Gy/fraction [4]. Regarding these results, we should take into account a higher sensitivity of the cervical spinal cord than of the thoracic one [9, 11]. In accordance, earlier papers also describe a 0.4% incidence of myelopathy at 45-50 Gy [12], but some authors recommend caution when the LQED₂ exceeds 48 Gy [10].

In our case, the patient received 30 Gy in 10 fractions and 12 days. The LQED₂ is 37.5 Gy for $\alpha/\beta = 2$ Gy and 40.4 Gy for $\alpha/\beta = 0.87$ Gy. Both of these calculated values are very unlikely to cause radiation myelopathy on their own, which made us consider the existence of a predisposing factor for its occurrence.

Furthermore, the clinical course was unusual for classic radiation-induced progressive myelopathy, with a rapid, complete, and stable resolution of the symptomatology under steroid therapy.

This atypical presentation suggests the contribution of the immunotherapy by pembrolizumab to the pathogenesis in this case.

As expected, an increasing number of studies focused on the synergistic effects of radiotherapy and immunotherapy and the benefits of the combination therapy, including at the central nervous system (CNS) level [7, 8]. Although radiation necrosis is a concern after stereotactic radiotherapy for brain metastases and ICI, the majority of studies reports no significant increase of adverse effects in the setting of ICI therapy and cranial irradiation [13], and the combination therapy with palliative irradiation proves to have a tolerable safety profile [14]. Furthermore, a recent study showed that palliative stereotactic or fractionated radiotherapy for vertebral metastasis was welltolerated and efficient in patients treated with ICI, with amelioration of the neurologic symptomatology and lowgrade fatigue as the main toxicity [15].

The occurrence of myelitis after radiotherapy and ICI has been reported in only three cases at present, to our knowledge. In melanoma patients, after ipilimumab/nivolumab, with worsening after pembrolizumab [16], in another case, after treatment with ipilimumab [17] and at an NSCLC patient after durvalumab [6]. A complete recovery was not obtained in either of these cases and the incriminated drug was not rechallenged.

At a histopathological level, the changes observed in radiation-induced late spinal injuries consist of gliosis, demyelination, and areas of white matter necrosis occurring after 3-5 months of irradiation and vascular damage, as a later event, usually appearing after more than 10 months of irradiation [2, 3]. Although the cellular and molecular mechanisms are still in debate, the damage to the endothelial cells together with the oligodendrocytes seem to have major roles in the process of demyelination, with both early and late hyperpermeability and disruption of the blood – spinal cord barrier being main events in the development of spinal injury. In addition, astrocytes and microglia were also shown to have an active role in radiation myelopathy by their response to and release of inflammatory cytokines. As such, the release by these stimulated cells of $TNF\alpha$ has the potential to cause, directly or via IL-6, cytotoxic effects to oligodendrocytes and the endothelium, being associated with demyelination [2, 3]. Moreover, the astrocytes induce hyperpermeability through the release of VEGF and NOS [3].

A consistent description of the mechanism of toxicity at the CNS level of checkpoint inhibitors is lacking, and the rare cases are mainly reported in the presence of a CTLA-4 inhibitor [18, 19]. However, based on the observations from demyelinating inflammatory disorders, the increased migration of autoantibodies, the damage of neuronal cells by T-cells, and inflammation-mediated by cytokines, such as TNF α and IL-6, might be involved [19]. Moreover, the anti-TNF α drug, infliximab, proved successful, after the failure of steroid therapy, in the treatment of ipilimumabinduced necrotizing myelopathy [20] and of progressive transverse myelitis, which occurred after concurrent ipilimumab/nivolumab and spinal irradiation and worsened on pembrolizumab [16], both in melanoma patients.

These observations further reiterate the presumption of enhanced cytokine-mediated inflammatory reaction on focal post-radiation chronic inflammatory state as a possible CNS toxicity of the combination of radiotherapy and ICI.

Given the previously mentioned safety results of the association of radiotherapy and immunotherapy, an alternate explanation that we should take into consideration in our case is a possible radiation recall phenomenon.

Radiation recall is an acute inflammatory reaction, confined to a previously irradiated area, triggered by the administration of various chemotherapy, targeted therapies or even, recently, by immunotherapy [21].

The pathogenic mechanisms of radiation recall are not yet fully understood but a possible explanation is the hypersensitivity reaction, with the upregulation by the precipitating drug of pro-inflammatory cytokines, which are secreted at low levels by previously irradiated cells, and the exacerbation of the inflammatory reaction [21].

Radiation recall myelopathy has already been described with paclitaxel and dabrafenib [22, 23]. Likewise, several papers have reported radiation recall dermatitis or pneumonitis with the administration of ICI [24, 25].

In the existing literature referring to the radiation recall phenomenon, there have been reported good responses to steroid therapy and the rechallenging of the triggering drug does not necessarily elicit the inflammatory reaction [21], as was also the case for our patient. What is more, a safe rechallenge with nivolumab has been reported in a case of radiation recall pneumonitis [24], but never before after myelitis.

The immunotherapy could have an additional effect on the radiotherapy's complications, amplifying the delayed inflammatory medullary reaction post-radiotherapy. However, this reaction can be reversible with the discontinuation of immunotherapy and steroid treatment and, if necessary, the rechallenge of immunotherapy remotely after the toxicity episode could remain an option, as shown by this case.

As these two treatment modalities are increasingly being used in close sequence, it is important to draw attention to the new array of potential additive adverse effects and report possible strategies for their management.

Abbreviations

ALK: Anaplastic lymphoma kinase; CNS: Central nervous system; CT: Computed tomography; CTLA-4: Cytotoxic T-lymphocyte antigen-4; DRM: Delayed radiation myelopathy; EGFR: Epidermal growth factor receptor; Gy: Gray; ICI: Immune checkpoint inhibitor; IL-6: Interleukin-6; LQED₂: Linear-Quadratic Equivalent Dose at 2 Gy per fraction; MRI: Magnetic resonance imaging; NOS: Nitric oxide synthase; NSCLC: Non-small-cell lung cancer; PD-1: Programmed cell death protein-1; PD-L1: Programmed death-ligand 1; TNFa: Tumor necrosis factor alpha; VEGF: Vascular endothelial growth factor

Acknowledgments

Not applicable.

Authors' contributions

LC: conceived the case report, involved in decision making and care for the patient, revised the initial draft and reviewed the manuscript. MC: wrote the

initial draft of manuscript. AB and AL: created and interpreted the radiologic images and reviewed the manuscript. DR: interpreted the imagistic and biologic examinations and reviewed the manuscript. MAM, FCB, and NG reviewed the manuscript. All authors read and approved the final manuscript.

Funding

No funding was required for this paper.

Availability of data and materials

Data sharing is not applicable to this article as no datasets were generated or analyzed during the current study.

Ethics approval and consent to participate

Not applicable.

Consent for publication

Consent for publication was obtained from the patient.

Competing interests

NG reports fees from Bristol-Myers Squibb, Merck Sharp & Dohme, Roche/ Genentech, and AstraZeneca for consultancy, travel, research outside the submitted work. The remaining authors declare that they have no competing interests.

Author details

¹Department of Medical Oncology, Institut Curie, Saint Cloud, France.
²Department of Radiotherapy, Institut Curie, Saint Cloud, France.
³Department of Radiology, Institut Curie, Saint Cloud, France.
⁴Department of Medical Oncology, Institut Curie, Paris, France.
⁵Université de Lyon, Université Claude Bernard Lyon 1, Lyon, France.
⁶Université de Versailles
Saint-Quentin-en-Yvelines, Université Paris-Saclay, Paris, France.
⁷Department of Neurology, Service de Santé des Armées, Hôpital d'instruction des Armées, Paris, France.
⁸Ecole du Val-de-Grâce, Service de Santé des Armées, Paris, France.

Received: 2 September 2019 Accepted: 31 October 2019 Published online: 21 November 2019

References

- Ricard D, Durand T, Tauziède-Espariat A, Leclercq D, Psimaras D. Neurologic complications of radiation therapy. In: Schiff D, Arrillaga I, Wen PY, editors. Cancer neurology in clinical practice: neurological complications of Cancer and its treatment. Cham: Springer International Publishing; 2018. p. 241–73. [cited 2019 Jun 23]. Available from: https://doi.org/10.1007/978-3-319-57901-6_14.
- Schultheiss TE, Stephens LC, Maor MH. Analysis of the histopathology of radiation myelopathy. Int J Radiat Oncol Biol Phys. 1988;14:27–32.
- Okada S, Okeda R. Pathology of radiation myelopathy. Neuropathology. 2001;21:247–65.
- Kirkpatrick JP, van der Kogel AJ, Schultheiss TE. Radiation dose-volume effects in the spinal cord. Int J Radiat Oncol Biol Phys. 2010;76:S42–9.
- Lewitzki V, Andratschke N, Kuhnt T, Hildebrandt G. Radiation myelitis after hypofractionated radiotherapy with concomitant gefitinib. Radiat Oncol. 2015;10:29.
- Kubo K, Wadasaki K, Yamane H, Doi M. Radiation myelitis after durvalumab administration following chemoradiotherapy for locally advanced non-small cell lung cancer: an illustrative case report and review of the literature. Int Canc Conf J. 2019; [cited 2019 Apr 8]; Available from: https://doi.org/10. 1007/s13691-019-00367-5.
- Gong J, Le TQ, Massarelli E, Hendifar AE, Tuli R. Radiation therapy and PD-1/ PD-L1 blockade: the clinical development of an evolving anticancer combination. J Immunother Cancer. 2018;6:46.
- Sharabi AB, Lim M, DeWeese TL, Drake CG. Radiation and checkpoint blockade immunotherapy: radiosensitisation and potential mechanisms of synergy. Lancet Oncol. 2015;16:e498–509.
- Schultheiss TE. The Radiation Dose–Response of the Human Spinal Cord. Int J Radiat Oncol Biol Phys. 2008;71:1455–9.
- Macbeth FR, Wheldon TE, Girling DJ, Stephens RJ, Machin D, Bleehen NM, et al. Radiation myelopathy: estimates of risk in 1048 patients in three randomized trials of palliative radiotherapy for non-small cell lung cancer. The Medical Research Council Lung Cancer Working Party. Clin Oncol (R Coll Radiol). 1996;8:176–81.

- Adamus-Górka M, Brahme A, Mavroidis P, Lind BK. Variation in radiation sensitivity and repair kinetics in different parts of the spinal cord. Acta Oncol. 2008;47:928–36.
- 12. Marcus RB, Million RR. The incidence of myelitis after irradiation of the cervical spinal cord. Int J Radiat Oncol Biol Phys. 1990;19:3–8.
- Hubbeling HG, Schapira EF, Horick NK, Goodwin KEH, Lin JJ, Oh KS, et al. Safety of combined PD-1 pathway inhibition and intracranial radiation therapy in non-small cell lung Cancer. J Thorac Oncol. 2018;13:550–8.
- Bang A, Wilhite TJ, Pike LRG, Cagney DN, Aizer AA, Taylor A, et al. Multicenter evaluation of the tolerability of combined treatment with PD-1 and CTLA-4 immune checkpoint inhibitors and palliative radiation therapy. Int J Radiat Oncol Biol Phys. 2017;98:344–51.
- Fareed MM, Pike LRG, Bang A, Huynh MA, Taylor A, Spektor A, et al. Palliative Radiation Therapy for Vertebral Metastases and Metastatic Cord Compression in Patients Treated With Anti-PD-1 Therapy. Front Oncol. 2019: 9 [cited 2019 Jul 31]. Available from: https://www.ncbi.nlm.nih.gov/pmc/ articles/PMC6450051/.
- Chang VA, Simpson DR, Daniels GA, Piccioni DE. Infliximab for treatmentrefractory transverse myelitis following immune therapy and radiation. J Immunother Cancer. 2018;6 [cited 2019 Apr 22] Available from: https:// www.ncbi.nlm.nih.gov/pmc/articles/PMC6303890/.
- O'Kane GM, Lyons TG, Colleran GC, Ahmad MW, Alken S, Kavanagh EC, et al. Late-onset paraplegia after complete response to two cycles of Ipilimumab for metastatic melanoma. ORT. 2014;37:757–60.
- Bompaire F, Mateus C, Taillia H, De Greslan T, Lahutte M, Sallansonnet-Froment M, et al. Severe meningo-radiculo-neuritis associated with ipilimumab. Investig New Drugs. 2012;30:2407–10.
- Conry R. Central nervous system toxicities of anti-cancer immune checkpoint blockade. J Neurol Neuromedicine. 2016;1:39–45.
- Abdailah A-O, Herlopian A, Ravilla R, Bansal M, Chandra-Reddy S, Mahmoud F, et al. Ipilimumab-induced necrotic myelopathy in a patient with metastatic melanoma: a case report and review of literature. J Oncol Pharm Pract. 2016;22:537–42.
- Burris HA, Hurtig J. Radiation recall with anticancer agents. Oncologist. 2010; 15:1227–37.
- McClelland S, Cooper PH, Acheson AK, Ciporen JN, Jaboin JJ, Mitin T. Radiation recall myelitis following paclitaxel chemotherapy: the first reported case. J Radiosurg SBRT. 2018;5:331–4.
- Ejlsmark MW, Kristiansen C, Eriksen JG, Hansen O, Bastholt L. Recall radiation myelitis after stereotactic radiation and dabrafenib in metastatic melanoma. Acta Oncol. 2017;56:109–10.
- 24. Thoré P. Radiation recall pneumonitis in a patient treated by Nivolumab for non-small cell lung Cancer, No Relapse with Rechallenge, vol. 3; 2018.
- Dhanushkodi M, Iyer P, Ananthi B, Krishnamurthy A. Nivolumab-induced radiation recall dermatitis (RRD). Indian J Gynecol Oncolog. 2019;17:21.

Publisher's Note

Springer Nature remains neutral with regard to jurisdictional claims in published maps and institutional affiliations.

Ready to submit your research? Choose BMC and benefit from:

- fast, convenient online submission
- thorough peer review by experienced researchers in your field
- rapid publication on acceptance
- support for research data, including large and complex data types
- gold Open Access which fosters wider collaboration and increased citations
- maximum visibility for your research: over 100M website views per year

At BMC, research is always in progress.

Learn more biomedcentral.com/submissions

